

Fig. 1

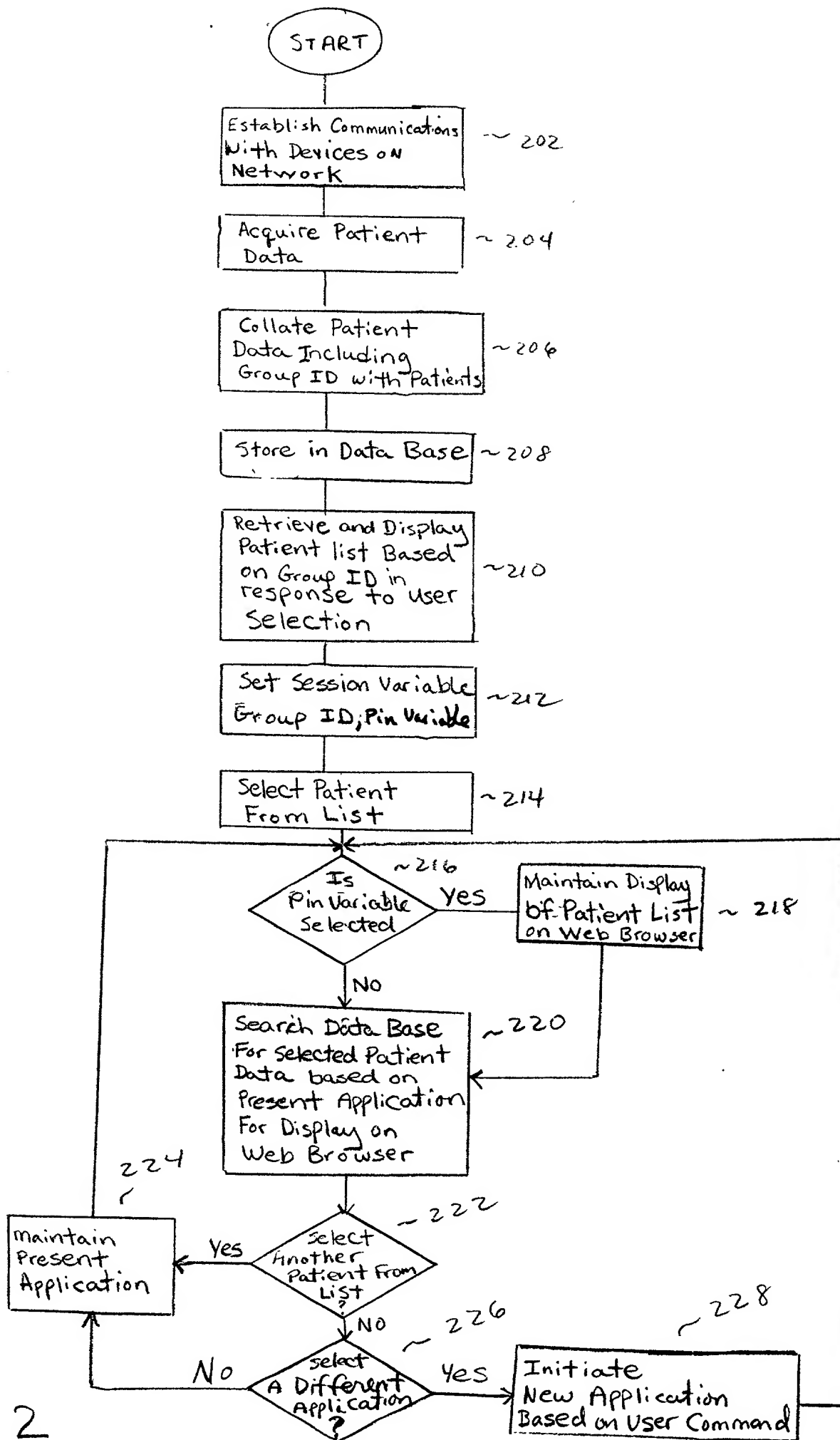

FIG. 2

319

319b 319c 319a

FIG. 3A



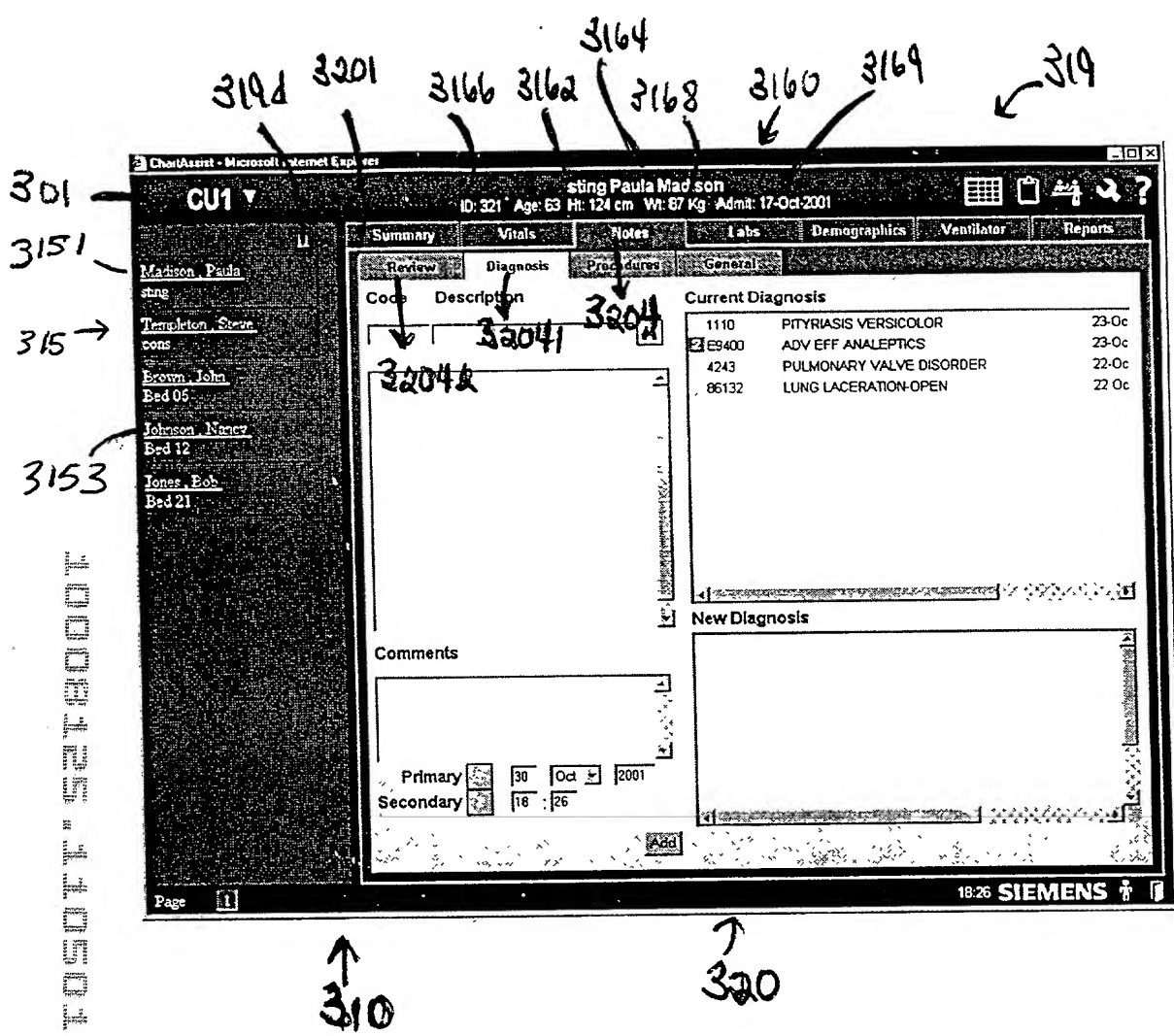

319

3201 →

FIG. 3C

030

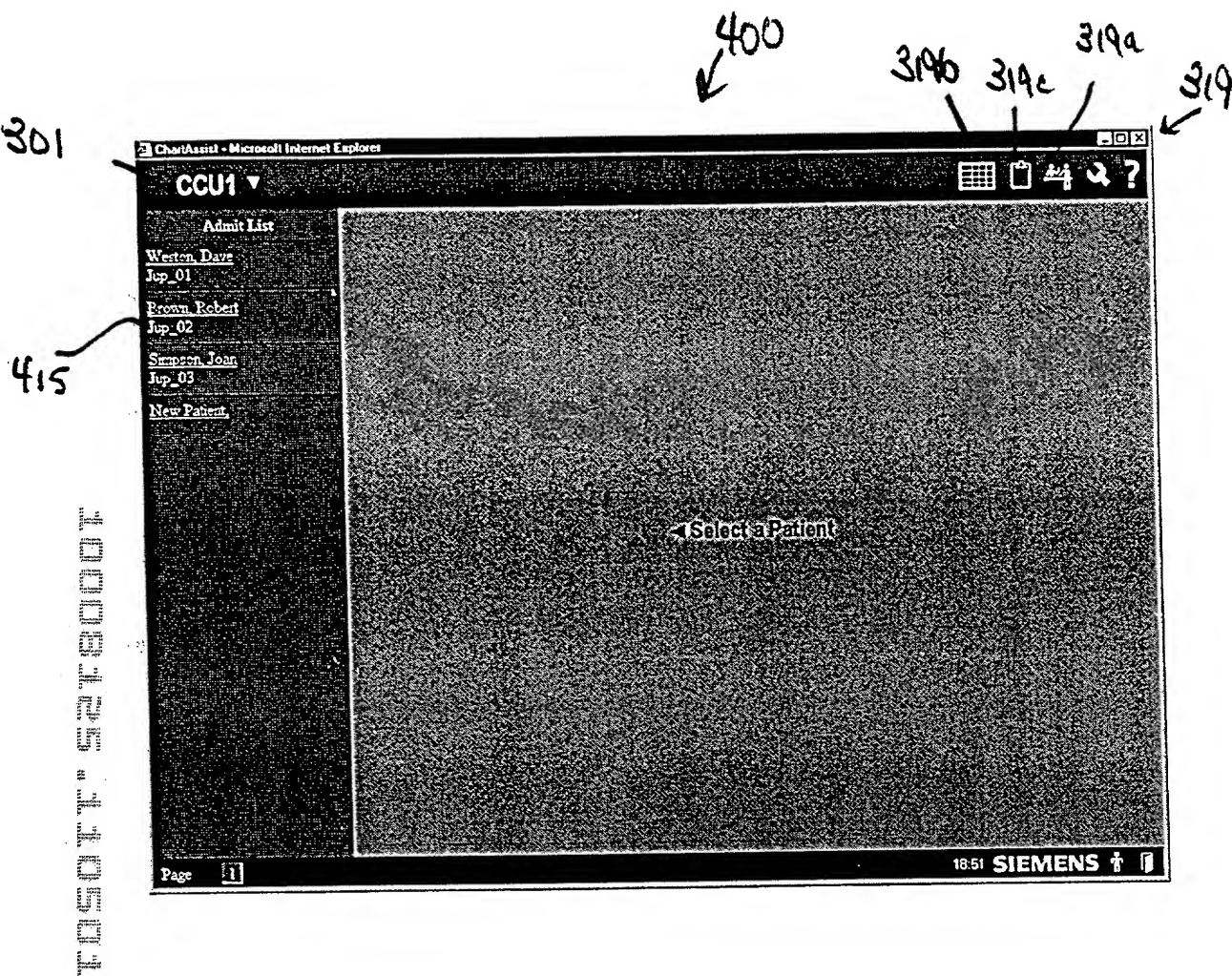

Fig. 4

3196

NAME	STATUS	TIME	DIAGNOSIS	PROCEDURE	ASST	MD	PN
Madison, Paula ID: 321 bed: sting		16 hrs	PULMONARY VALVE DISORDER LUNG LACERATION-OPEN	Bypass surgery		JDM	PEG
Templeton, Steve ID: 369 bed cons	Liquid Diet	2 hrs				REF	OKL
Brown, John ID: 023-43-5436 bed Bed 06 			TIBIA & FIBULA FRACTURE*	Pin Fibula			
Johnson, Nancy ID: 943-43-1645 bed Bed 12 							
Jones, Bob ID: 923-23-4356 bed Bed 21 	Went to OR at 7:30 AM		TRAUMATIC BRAIN HEM NEC				

[illegible]

218

315

530

540

550

560

570

580

Fig. 5

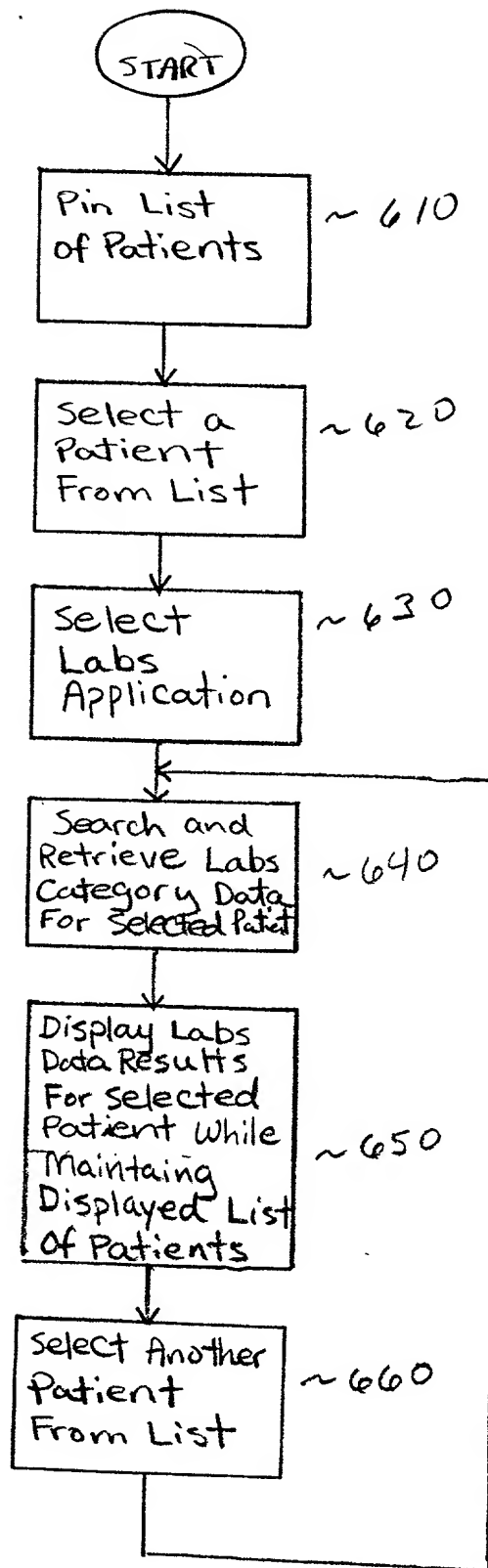

FIG. 6a



301

319d

315

10008125 10501

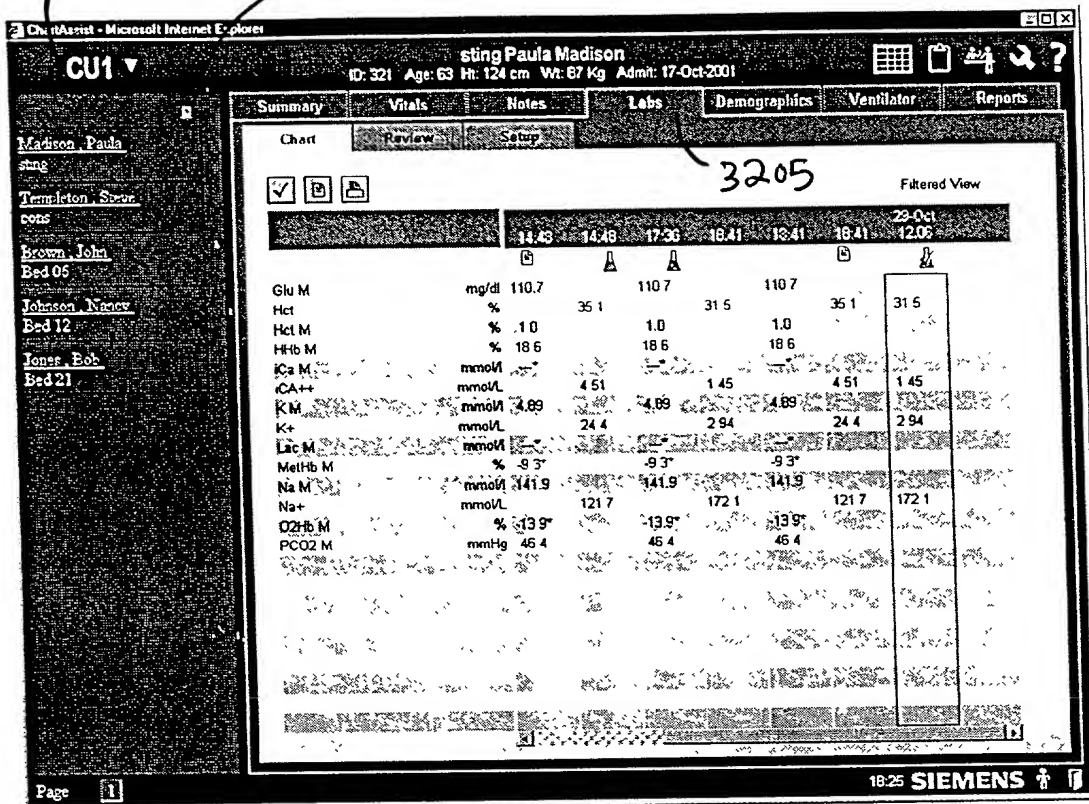

Fig 6b

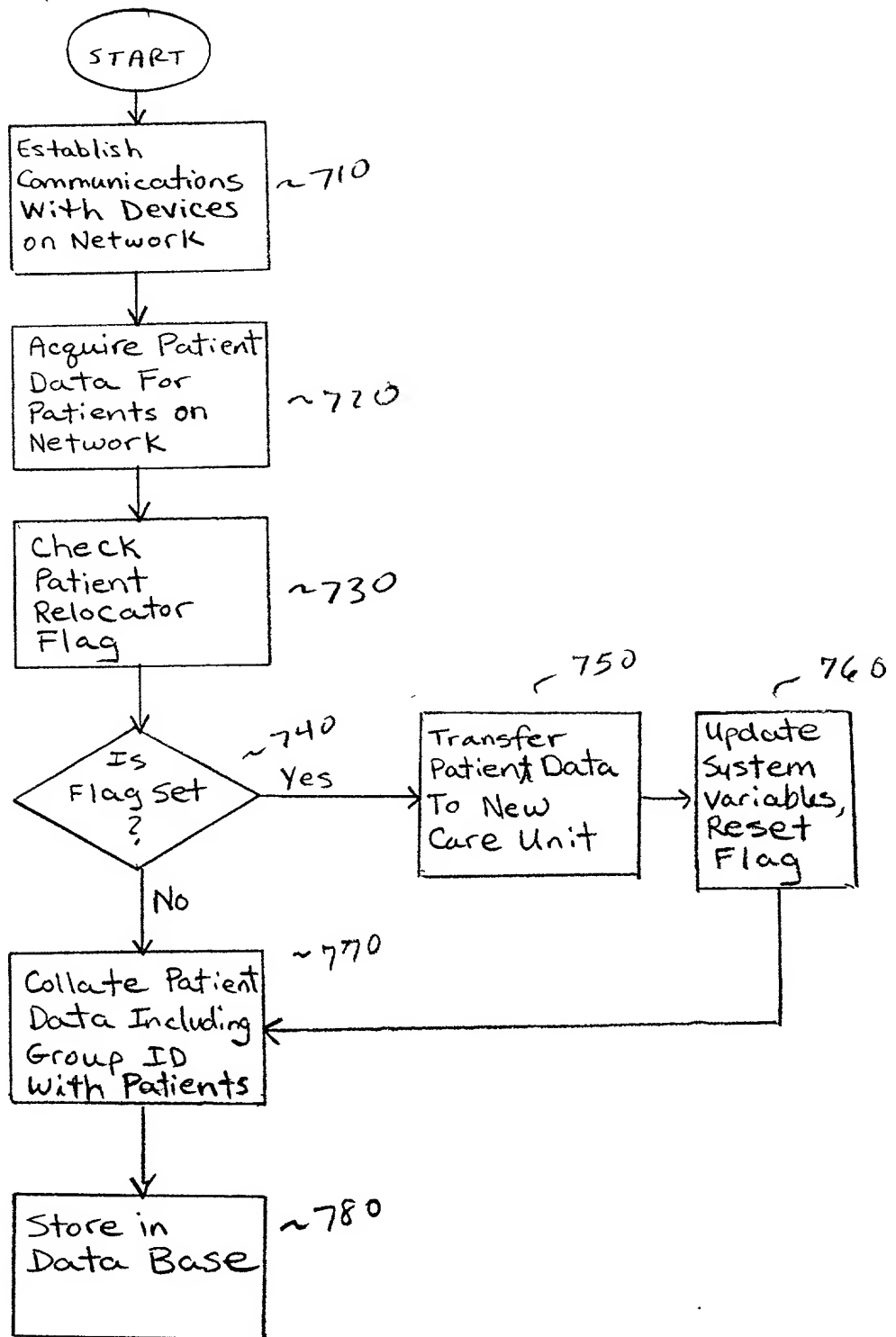

FIG. 7

319

301

FIG. 8A

Year	1994	1995	1996	1997	1998	1999	2000	2001	2002	2003	2004	2005	2006	2007	2008	2009	2010	2011	2012	2013	2014	2015	2016	2017	2018	2019	2020	2021	2022	2023	2024	2025	2026	2027	2028	2029	2030	2031	2032	2033	2034	2035	2036	2037	2038	2039	2040	2041	2042	2043	2044	2045	2046	2047	2048	2049	2050	2051	2052	2053	2054	2055	2056	2057	2058	2059	2060	2061	2062	2063	2064	2065	2066	2067	2068	2069	2070	2071	2072	2073	2074	2075	2076	2077	2078	2079	2080	2081	2082	2083	2084	2085	2086	2087	2088	2089	2090	2091	2092	2093	2094	2095	2096	2097	2098	2099	2100
1994	1995	1996	1997	1998	1999	2000	2001	2002	2003	2004	2005	2006	2007	2008	2009	2010	2011	2012	2013	2014	2015	2016	2017	2018	2019	2020	2021	2022	2023	2024	2025	2026	2027	2028	2029	2030	2031	2032	2033	2034	2035	2036	2037	2038	2039	2040	2041	2042	2043	2044	2045	2046	2047	2048	2049	2050	2051	2052	2053	2054	2055	2056	2057	2058	2059	2060	2061	2062	2063	2064	2065	2066	2067	2068	2069	2070	2071	2072	2073	2074	2075	2076	2077	2078	2079	2080	2081	2082	2083	2084	2085	2086	2087	2088	2089	2090	2091	2092	2093	2094	2095	2096	2097	2098	2099	2100	

10

22  
26  
6  
11

013

320

3153

1000215 10501

301

3201

3160

319



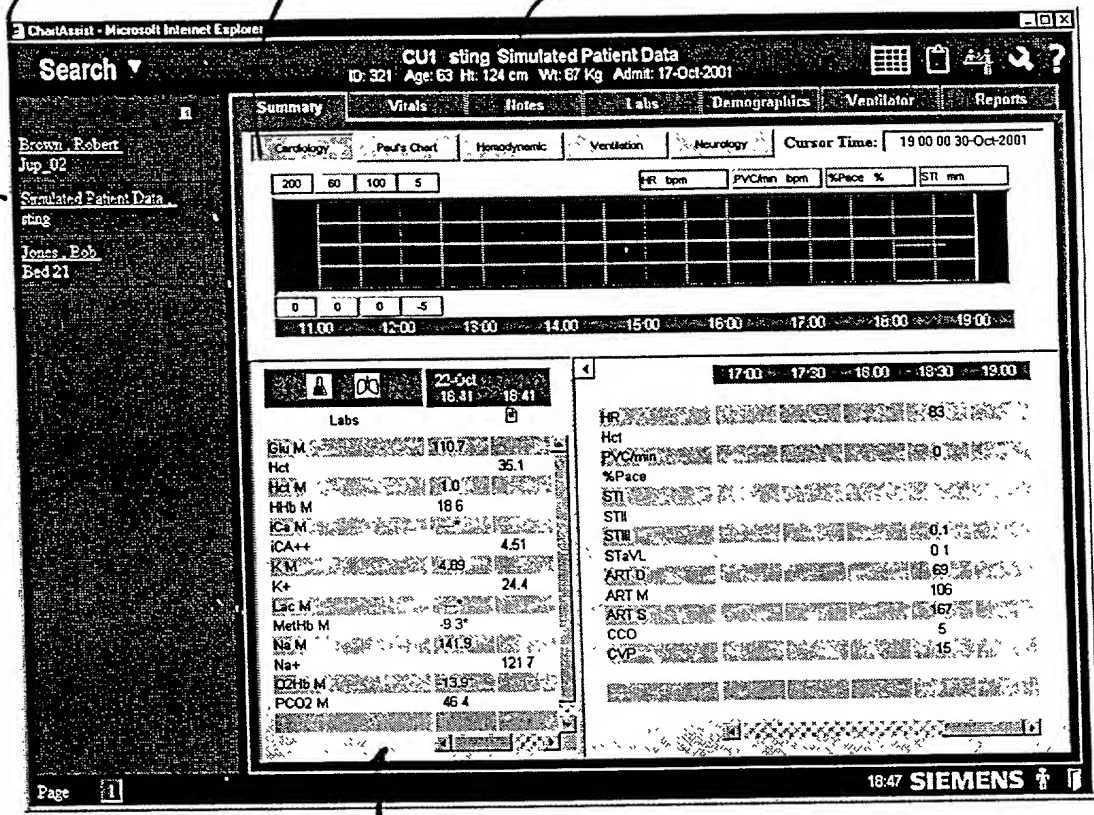

310

320

Fig 80

1000425-10901

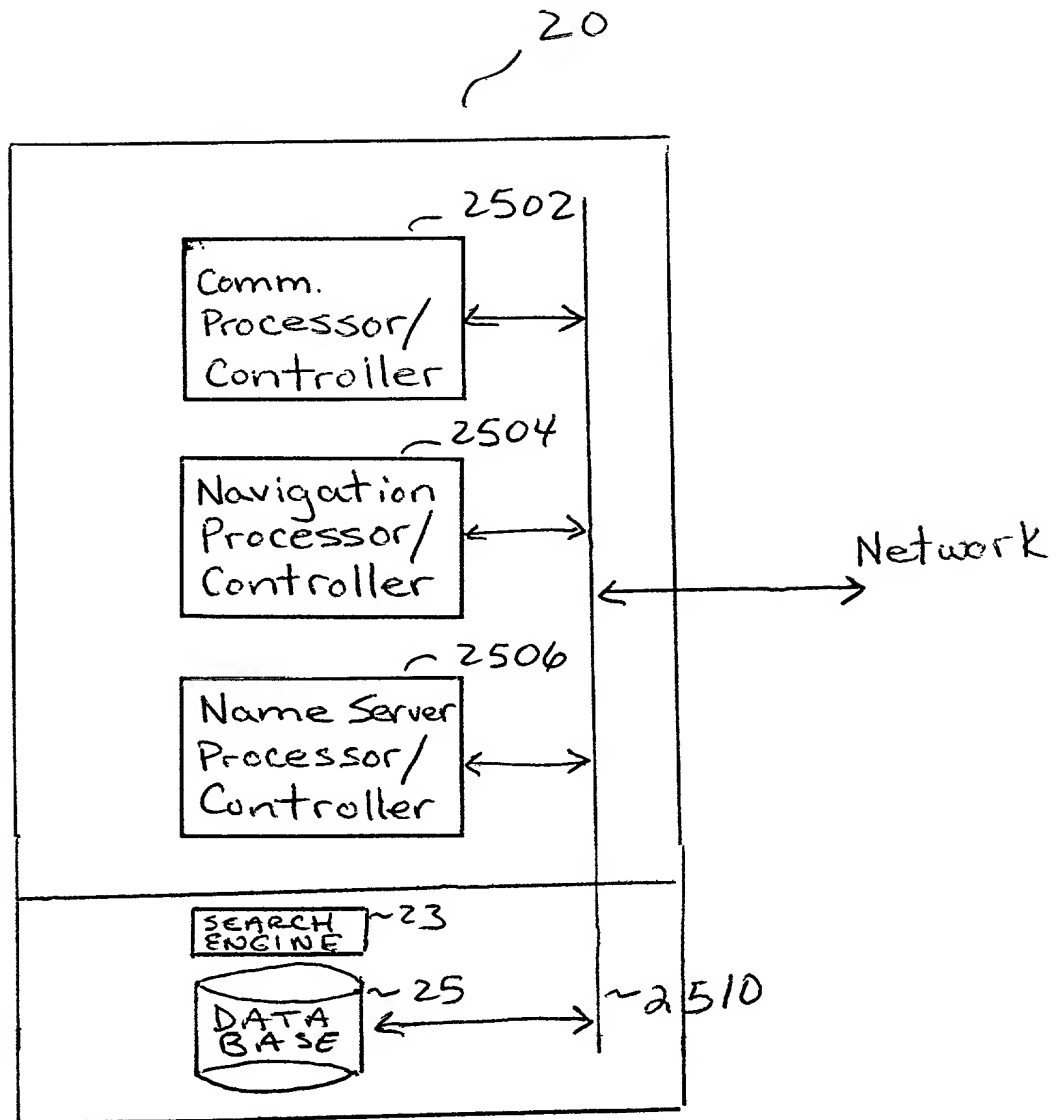

FIG. 9